# Turkish Journal of Geriatrics 2009; 13 (2): 138-144

Hernando RAFAEL

İletişim (Correspondance)

Hernando RAFAEL Universidad Nacional Autònoma de Mèxico Neurosurgeon, MEXICO CITY, MEKSİKA Tlf: +5255 5532 9101 e-posta: hrtumi@yahoo.com

Geliş Tarihi: 06/05/2009 (*Received*)

Kabul Tarihi: 15/07/2009 (Accepted)

Universidad Nacional Autònoma de Mèxico Neurosurgeon, MEXICO CITY, MEKSİKA REVIEW ARTICLE

## THERAPEUTIC METHODS AGAINST AGING

#### ABSTRACT

 $S_{1990}$ , Rudman and colleagues reported for the first time, rejuvenation in persons over 61 years of age following the administration of GH. Since then and to date, four therapeutic methods are used against aging: 1) administration of exogenous GH; 2) administration of exogenous growth hormone-releasing hormone (GHRH); 3) administration of secretagogue products, and finally, 4) hypothalamic revascularization. With all of them, rejuvenation is evident, but in different degrees. Therefore, the aging process is a disease, which is initiated in the arcuate nucleus of the hypothalamus secondary to ischemia by atherosclerosis in supraclinoid carotids.

Key Words: Aged; Arcuate nucleus/pathology; Hypothalamus/pathology; Omentum/ transplantation.

DERLEME

### YAŞLANMAYA KARŞI TEDAVİ YÖNTEMLERİ

#### Öz

B<sup>ü</sup>yüme hormonu (GH) sekresyonunda yaşla birlikte azalma olduğunu 80'lerden bu yana biliyoruz. Ancak, 61 yaş üzeri kişilerde GH uygulanmasından sonra gençleşme olduğunu, Temmuz 1990'da ilk kez Rudman ve meslektaşları bildirmişlerdir. O tarihten bu yana, yaşlanmaya karşı dört tedavi yöntemi kullanılmıştır: 1) eksojen GH uygulanması; 2) eksojen büyüme hormonu salgılayıcı hormon (GHRH) uygulanması; 3) sekretagog ürünleri uygulanması ve son olarak 4) hipotalamus revaskülarizasyonu. Hepsinin kullanımıyla, gençleşme açıkça gözlenmektedir ancak farklı derecelerdedir. Yaşlanma süreci, hipotalamusun arkuat nükleusunda, supraklinoid karotis aterosklerozuna bağlı iskemi nedeniyle başlayan bir hastalıktır.

**Anahtar Sözcükler:** Yaşlı; Arkuat nukleus/patoloji; Hipotalamus/patoloji; Omentum/transplantasyon.



#### INTRODUCTION

**B**opment, which produce important anatomical and physiological changes with age, due to a gradual loss of cells from all parts of the body. In 1981, Rudman and associates (1) reported a direct correlation between decreasing growth hormone (GH) levels and effects of aging, especially in persons over 30 years of age. Later on, other authors (2,3) reported that GH replacement therapy in GH deficient young people and adults has a role in the regulation of body composition: muscle volume of the thigh increases and by contrast, the adipose tissue decreases.

In July 1990, Rudman, et al. (4) published for the first time their clinical discovery about rejuvenation following subcutaneous administration of biosynthetic human GH for six months to 12 healthy men from 61 to 81 years old. Since then and to date, several authors have confirmed this clinical observation, and all of them conclude that the aging process is characterized by a progressive reduction in the daily spontaneous GH secretion associated with declining levels of the insulin-like growth factor-I (IGF-I) also known as somatomedin C. However, the **primary cause** of this progressive deficiency with increasing age, is little known. Thereby, in this review article, I will analyse the implicated structures in the regulation of the GH secretion.

#### Vascularization of The Hypothalamus

A diencephalic structure, the hypothalamus, has a mean height of 10-mm and a mean anteroposterior diameter of 15-mm (5) and weighs about 4-gr in the average adult human brain (6). It is a neuroendocrine structure very vascularized and with many afferent and efferent projections.

Normally the anterior part (constituted by suprachiasmatic, supraoptic, preoptic, anterior, perifornical and paraventricular nuclei) obtains its blood supply from anterior perforating arteries (APAs) originating from the supraclinoid carotids (C4 segments) and anterior half of the circle of Willis (7,8).The middle part (arcuate nucleus and ventromedial, dorsomedial and lateral nuclei) receives its blood supply from the APAs derived from the posterior communicating arteries (PCoAs) (7,9). The posterior part (mamillary bodies, tuberal and posterior nuclei) are supplied by posterior perforating arteries (PPAs) arising from the distal end of the basilar artery and posterior half of the circle of Willis (5,7,10). In most cases, this vascular standard has anatomical variations in relation to number, caliber and distribution of these perforating arteries. In the hypothalamic parenchyma, the number of capillaries is influenced by the demand of parenchymal elements (glia and neurons) from the bloodstream (11-13). There are not end-arteries, but on the contrary, their terminal branches have anastomoses with branches of another origin as APAs, PPAs or medial lenticuloestriate arteries. The capillary walls in these highly vascularized nuclei are fused with the membranes of neuronal perikaya and process (14,15). In these areas of contact, there is no evidence of glial interposition between the neuronal and vascular elements (neuronal-vascular relationships). Such neuronal-vascular contacts are evident in the supraoptic and paraventricular nuclei (11,14,15).

Therefore, the function and number of hypothalamic neurons is related with the degree of vascularization, since before and during the first years of life.

#### Hypothalamic Dysfunction and Ischemia

Atherosclerosis is a chronic inflammatory disease (16) that initiates in the aortic arch and progresses in the aorta and its main branches (17,18). It is detected in the first decades of life (fetal life and childhood) in both sexes with equal frequency in men and women, due essentially to mechanical stresses (primary factor) generated by blood flow, which provoke a reactive biological response in the intima, i.e., atherosclerotic changes in children; in adolescents and adults, due to primary and secondary factors (or risk factors) which accelerate the development of atherosclerosis (17,19).

Between 25 and 30 years of age, changes occur in the human brain related with cerebral blood flow (CBF) and neuroendocrinological disorders. First, the CBF declines progressively to mean values of adults (50 to 55 ml/100gr/min) until about 55 years of age (17,20), and then CBF is reduced a little more with age (21,22). Second, arteriographic (23) and autopsy (24) studies have revealed atherosclerotic changes at the supraclinoid carotids in 4.3% of the cases and at the distal end of the basilar artery in 8%. Later on, these atheromatous lesions increase with age. Thus, the atherosclerotic plaques located at the mouths of the APAs originated from the C4 segments and circle of Willis can cause stenosis or occlusion and therefore, progressive hypoperfusion and hypometabolism in the hypothalamic nuclei. Third, GH secretion by the adenohypophysis tends to decline with age (1,25) and on practically every person after 30 years, there is a direct correlation between decreasing GH levels and effects of aging. In other words, the aging process appears about the age of 30. Fourth, the dehydroepiandrosterone (DHEA), main precursor of the testosterone and estrogens, declines rap-

idly and markedly after the age of 25 years (26), due to a decreasing secretion of luteinizing hormone, which acts on Levdig testis cells (27). Thus, a reduced concentration of serum testosterone can cause visceral obesity, decreased libido, erectile dysfunction and decreased volume of semen, and moreover, the hypotestosteronemia is a risk factor for the development of atherosclerosis (28,29). Fifth, the arcuate nucleus, ventromedial nuclei, tuber cinereum and the preoptic nuclei are the producing hypothalamic nuclei of growth hormone-releasing homone (GHRH) and luteinizing hormone-releasing hormone (LHRH) (30,31), which receive vascularization from several arterioles and capillaries originating from the collateral branches of the C4 segments and circle of Willis (7,9). Through the hypophyseal portal system in the median eminence, both hormones (GHRH and LHRH) conclude in the adenohypophysis and then, GH secreted by the pituitary acts on the liver to stimulate the production of somatomedins (sulphation factors), especially of somatomedin C. Therefore, normal vascularization of the producing hypothalamic nuclei of GHRH is essential for the synthesis and secretion of GHRH (9,23). Sixth, the total number of neurons in the arcuate nucleus decrease with age (33). This finding suggests that in the mature brain, the neurogenesis starting from undifferentiated cells (stem cells) (34,35) located in the walls of the third ventricle (subventricular zone) decline



with age and disappear (36). That is, about the age of 30, stem cells located in this hypothalamic region are scarce or do not exist, and in contrast, there is a progressive deterioration of adult cell groups in the arcuate nucleus, especially of GHRH and neuropeptide Y (NPY) neurons.

In conclusion, these above-mentioned findings indicate that the aging process **is initiated** in the producing hypothalamic nuclei of GHRH, especially in the arcuate nucleus; due to a progressive hypoperfusion and hypometabolism in this nuclei provoked by atherosclerotic plaques located at the mouths of the PCoAs and superior hypophyseal arteries originating from the C4 segments. For these reasons, I believe that aging is not a normal biological process but a disease (39).

#### **Treatments to Increase The GH Levels**

Since 1990 and to date, four therapeutic methods have been used against aging (Figure 1) and the purpose is to reverse the decline in GH secretion that occurs during the aging process.

*Treatment with GH.* Exogenous GH administration is effective because it increases the GH and somatomedin C levels in bloodstream, and in a conventional replacement dose, can provoke rejuvenation in several tissues of the body, especially in the skin (4,40,41). Many of the target effects of GH are

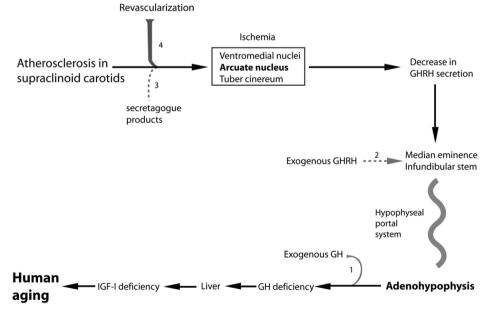

Figure 1— Schematic representation of the aging process and its treatment. GH, growth hormone; GHRH, growth hormone-releasing hormone; IGFI, insulin-like growth factor I. The revascularization favours the synthesis and secretion of endogenous GHRH and GH.



mediated by somatomedin C, which is predominantly produced in the liver. The secretion of somatomedin C is regulated by GH and through the IGF-I exert many biological effects such as 1) incorporation of sulfates in the cartilage in the form of chondroitin sulfate; 2) transformation of amino acids in proteins, especially in the synthesis of insulin, deoxyribonucleic acid (DNA) and ribonucleic acid (RNA), and 3) favouring the conversion of proline in hydroxyproline in the cartilage (13). Likewise, GH associated with insulin and thyroxine are necessary requirements for growth and proliferation of cells in the entire body and in the encephalon. The absence of changes in bone density reported by some authors (4,40) could be due to a vascular impairment in bone and cartilage (13) and thus, GH does not terminate in these tissues. However, its use as an anti-aging therapy has not been approved by the Food and Drug Administration in the United States. Some authors (42) reported that exogenous GH in the healthy elderly is associated only with small changes in body composition and therefore, can not be recommended as an anti-aging therapy. On the contrary, other authors (43, 44)reported that the GH replacement therapy is safe and there is no evidence that this treatment increases de novo malignancies or tumor re-growth in patients. In my opinion, this antiaging therapy is only palliative or substitutive.

*Treatment with GHRH.* A physiological means for increasing endogenous GH levels is through the administration of GHRH (45,46). Daily subcutaneous injection of GHRH in elderly men and postmenopausal women for 4 months increased pulsatile GH secretion and serum somatomedin C levels without any adverse side effects (47). Nevertheless, this therapeutic method may fail in persons over 70 years of age, because the degree of atherosclerosis in the supraclinoid carotids is moderate or severe (9,21,48) and the exogenous GHRH does not reach the median eminence and/or adenohypophysis.

*Treatment with secretagogue products.* Oral or nasal administration of secretagogue products (also known as GH secretagogues) is another method to increase the GH secretion. These secretagogue products are chemically formed by a combination of amino acids, peptides, vitamins and minerals (40,49-51), which act on receptors in the arcuate nucleus and pituitary gland to stimulate the secretion of GH secretion. Oral administration of ghrelin (or MK-677) in healthy older adults may produce increased pulsatile GH secretion and some patients show clinical data of rejuvenation (51,52), due possibly to the activation of neuroendocrine neurons in the

arcuate nucleus (38,50,53). However, like the administration of GHRH, these GH secretagogues are uniformly less effective in older men and women than the use of exogenous GH. Because the components (amino-acids, peptides, vitamins and minerals, among others) in these secretagogue products do not terminate in the producing hypothalamic nuclei of GHRH, due to severe atherosclerosis in the C4 segments (9,21,23). In other words, the blood flow in the arcuate nucleus of elderly people is scarce.

*Hypothalamic revascularization.* The fourth therapeutic method against aging lies in to increase the blood flow in the hypothalamic nuclei and surrounding areas (48,54-56) to improve the function and survival of the residual arcuate nucleus, which is constituted normally by dopamine, GHRH and NPY neurons, as well as ependymal cells and tanycytes (37,38). In reality, it is a physiological method which can reverse the decline in GH secretion, i.e., this method favours the synthesis and secretion of GHRH.

1. Omental transplantation. Since January 2004, and to date, 8 patients (between 61 to 82 years of age) have been operated with this surgical technique. All of them received omental transplantation on the optic chiasma, carotid bifurcation and the anterior perforated space, due to hemiparesis, dysphasia or sensory disorders caused by essential arterial hypertension (EAH) and/or type 2 diabetes mellitus (DM). Preoperative CTscans showed stenosis in the supraclinoid carotids or in its terminal branches. The surgery was performed to improve the stroke. During the surgery we found: 1) moderate or severe atherosclerosis in the supraclinoid carotids and its terminal branches; 2) several exsanguinated and collapsed APAs, and 3) other collateral branches with residual blood flow centripetal to the origin of these vessels. Neurological improvement as well as EAH and the levels of circulating blood glucose were normalized since the first days after surgery (9,54,57). About 1 to 4 months after operation, the patients experienced some changes of progressive rejuvenation. These postoperative observations were findings and the pre-and postoperative pictures are recorded in videotapes. The first patient (9), a 82-year-old man experienced rejuvenation 4 months after omental transplantation. Two years later, he presented with decreased wrinkles, thick and humid skin, new hair growth blackcoloured and thereby, his white-hair was reduced to 50%, good elasticity of skin, increased muscle volume, the visceral obesity decreased, and had a sex life with orgasm 3 or 4 times a month. The pre-and postoperative picture was recorded on 4 videotapes. For these reasons, I believe that these results are due, essentially, to revascularization of the producing hypothalamic nuclei of GHRH and LHRH. Because the omentum, is the best tissue for development of vascular connections with underlying and adjacent zones and, through omental neovessels, the residual arcuate nucleus received an increase in blood flow, oxygen, neurotransmitters, neurotrophic factors, cytokines and omental stem cells (36,58,59). Therefore, appearance of neurogenesis in the hypothalamus through the omental stem cells is very probable. Thereby, this therapeutic method gives essentially nutrition, oxygen, and neurotropic factors since the first days after surgery (54-56). Thus, the function of neurons in ischemia and ischemic penumbra can improve, due to neuronal regeneration and/or neurogenesis.

2. Influence of aspirin. Recent clinical evidences suggest that the regular use of aspirin reduce the risk for myocardial infarction and stroke (60,61), as well as can improve or normalize EAH and hyperglycemia in patients with type 2 DM (62-64). High-dose aspirin (250 to 500 mg per day) against EAH and type 2 DM should be associated with 1 to 2 mg of clonazepam at night to reduce stress and/or sleep disorders (62,65). I think that these results are due to the anti-thrombotic and anti-inflammatory effects of aspirin (61,66) against atherosclerotic plaques located at the mouths of the APAs originated from the supraclinoid carotids and circle of Willis. Thus, the blood flow in the hypothalamic nuclei may be increased by recanalization. Moreover, we have also observed some clinical data of rejuvenation in the skin texture, muscle strength, body fat loss, black hair, and improvement of osteoarthritis in the spine and hands (unpublished observations)

#### CONCLUSIONS

**B**ased on the above-mentioned factors and rejuvenation Dobserved after hormonal replacement therapy or by means of hypothalamic revascularization, there is no doubt that aging is not a "normal phenomenon" but a disease, which is initiated (about 25 to 30 years of age) in the producing hypothalamic nuclei of GHRH by progressive ischemia, due to atherosclerotic plaques located at the mouths of the PCoAs and/or superior hypophyseal arteries. Moreover, the same ischemic process around the arcuate nucleus may also affect to other nuclei of the anterior and posterior hypothalamus and



cause type 2 DM or EAH. For these reasons, we must struggle against the pathogenesis of atherosclerosis to prolong the longevity.

#### References

- Rudman D, Kutner MH, Roger CM, LubinMF, Fleming GA, Bain RP. Impaired growth hormone secretion in the adult population:Relation to age and adiposity.J Clin Invest 1981;67:1361-1369.
- Jorgensen JOL, Pedersen SA, Thuesen L, et al. Beneficial effects of growth hormone treatment in GH-deficiency adults. Lancet 1989;1:1221-1225.
- Salomon F,Cuneo RC,Hesp R,Soksen PH. The effects of treatment with recombinant human growth hormone on body composition and metabolism in adults with growth hormone deficiency.N Engl J Med 1989;321:1797-1803.
- Rudman D, Axel G, Feller MD, Hoskote S, Nagraj MD, Gregory A,et al. Effects of human growth hormone in men over 60 years old. N Engl J Med 1990;323:1-6.
- Lang J. Surgical anatomy of the hypothalamus. Acta Neurochir (Wien) 1985;75:5-22.
- Eisenman JS, Masland W. The hypothalamus. In,Goldensohn ES and Appel SH.Scientific Approaches to Clinical Neurology .Vol II,Chapter 107.Philadelphia,Lea& Febiger 1977,pp 1886-1898.
- Daniel PM, Hammod JM, Daughaday WH. The arginin provocative test. An aid in diagnosis of hyposomatotropism. J Clin Endocrinol 1967;27:1129-1136.
- Rosner SS, Rhoton ALJr, Ono M, Barry M. Microsurgical anatomy of the anterior perforating arteries. J Neurosurg 1984;61:468-485.
- Rafael H. Rejuvenation after omental transplantation on the optic chiasma and carotid bifurcation. Case Rep Clin Pract Rev 2006;/:48-51. www.amjcaserep.com. Accessed on: 06.04.2009.
- Brassier G,Morandi X,Riffaud L,Mercier P. Basilar artery anatomy.J Neurosurg 2000;93:368-369.
- Finley KH. The capillary bed of the paraventricular and supraoptic nuclei of the hypothalamus. Res Publ Ass Ner Ment Dis 1938;18:94-109.
- 12. Page RB, Bergland RM.The neurohypophyseal capillary bed I:Anatomy and arterial supply.Am J Anat 1977;48:345-351.
- Rafael H. Degenerative spondylolisthesis and joint disease in adult people.Rev Hosp Jua Méx 2008;75(3):218-222. www.sociedaddecirugiahjm.com.mx. Accessed on: 04.03.2009.
- Scharrer E, Gaupp R.Nuere befunde und nucleus supraopticus und nucleus paraventricularis des menschen.Z Neurol 1933;148:766-772.
- 15. Felten DL, Crutcher KA. Neuronal-vascular relationships in the raphe nuclei,locus coeruleus,and substanti nigra in primates. Am J Anat 1979;155:467-472.



- Ross R.Atherosclerosis.An inflammatory disease.N Engl J Med 1999;340:115-126.
- Texon M. The hemodynamic concept of atherosclerosis.Bull N Yacad Med 1960;36:263-274.
- Martyn CN, Greenwald SE. Impaired synthesis of elastin in walls of aorta and large conduit arteries during early development as an initiating event in pathogenesis of systemic hypertension.Lancet 1997;350:953-955.
- Rafael H. Ayulo V,Lucar A. Patogenia de la aterosclerosis.Base hemodinámica y factores de riesgo.Rev Climaterio (Méx) 2003;6(33):135-138.
- 20. Kety SS. Human cerebral blood flow and oxygen consumption as related to aging. J Chronic Dis 1956;3(5):478-486.
- Stein BM,McCormick WF,Rodriguez JN,Taveras JM. Postmortem angiography of cerebral vascular system.Arch Neurol 1962;7:545-559.
- 22. Tateshima S, Tanishima K, Vinuela F. Hemodynamic and cerebrovascular disease.Surg Neurol 2008;70:447-453.
- Hass WK, Fields WS, North RR, Kricheff II, Chase NE, Bauer RB. Joint study of extracranial arterial occlusion.II.arteriography, techniques,sites,and complications. JAMA 1968;203: 961-968.
- 24. Flora GC, Baker AB, Loewenson RB, Klassen AC. A comparative study of cerebral atherosclerosis in males and females. Circulation 1968:38:859-869.
- Corpas E, Hartman SM, Blackman MR. Human growth hormone and human aging. Endocrine Rev 1993;14:20-39.
- Orentreich N, Brind JL, Rizer RL, Vogelman JH. Age changes and sex differentces in serum dehydroepiandrosterone sulfate concentration throughout adulthood. J Clin Endocrinol Metab 1984;59:551-555.
- Gray A, Feldman HA, McKinlay, Longcope C. Age, disease and changing sex hormone levels in middle-aged men: Results of the Massachusetts male aging study. J Clin Endocrinol Metab 1991;73:1016-1025.
- Sieminska L, Wojciechowska C, Swietochowska E, et al. Serum free testosterone in men with coronary artery atherosclerosis. Med Sci Monit 2003;9(5):CR162-166.
- Fukui M, Kitagawa Y, Nakamura N, et al. Association between serum testosterone concentration and carotid atherosclerosis in men with type 2 diabetes. Diabetes Care 2003;26:1869-1873.
- Sawyer ChH.Neuroendrocrine control of ovulation. In, Tower,DB(ed).The nervous system. Vol 1: The basic neuroscience.New York,Raven Press 1975,pp 191-236.
- Anderson K-E, Wagner G. Physiology of penile erection. Physiol Rev 1995;75:191-236.
- Rafael H.Hypothalamic ischemia and premature aging. Med Sci Monit 2007;13(7):LE9-10. www.medscimonit.com Accessed on: 02.02.2009.
- Leal S, Andrade JP, Paula-Barbosa MM, Madeira MD. Arcuate nucleus of the hypothalamus:Effects of age and sex. J Comp Neurol 1988;401:65-88.

- Quiñones-Hinojosa A ,Sanai N, Soriano-Navarro M, Gonzalez-Perez O, Mirzadeh Z, Gil-Perotin S, et al. Cellular composition and cytoarchitecture of the adult human subventricular zone. A niche of neural stem cells. J Comp Neurol 2006;494:415-434.
- Fowler ChD,Liu Y,Wang Z. Estrogen and adult neurogenesis in the amygdala and hypothalamus.Brain Res 2008;57(4):342-351.
- 36. Rafael H. Stem cells. J Neurosurg 2008;108:841-842.
- Beck B, Burlet A, Bazin R, Nicolas J-P, Burlet C. Elevated neuropetide Y in the arcuate nucleus of young obese zucker rats may contribute to the development of their overeating. J Nutr 1993;123:1168-1172.
- Kawano H,Daikoku S. Somatostating-containing neuron systems in the rats hypothalamus:Retrograde tracing and immunohistochemical studies. J Comp Neurol 1998;27:293-299.
- Rafael H. Rejuvenation in older adults receiving oral ghrelin. Ann Intern Med 2009;150(9): 653-654.
- Khorram O. Use of growth hormone and growth hormone secretagogues in aging:Help or harm.Clin Obst Gynecol 2001;44:893-901.
- Parker ML, Hammod JM, Daughaday WH. The arginin provocative test. An aid in diagnosis of hypsomatotropism. J Clin Endocrinol 1967;27:1129-1136.
- 42. Liu H, Bravata DM, Olkin I, et al. Systematic review: The safety and efficacy of growth hormone in the healthy elderly. Ann Intern Med 2007;146(2):104-116.
- Kerckoff H. Manejo de la somatotropina sintética como terapia anti-envejecimiento. Rev Climaterio (Méx) 2004;7(42):245-249.
- 44. Verohoeven HC, De RL. Growth hormone replacement therapy: IS IT SAFE?. The Aging Male 2005;8(2):121-122.
- 45. Vance ML, Kaiser DL, Martha PM Jr. Lack of in vivo somatotropin desensitization or depletion after 14 days of continuous growth hormone(GH) releasing hormone administration in normal men and a GH-deficient boy. J Cln Endocrinol Metabol 1989;68:22-28.
- 46. Laron Z. Growth hormone secretagogue.Clinical experience and therapeutic potencial. Drugs 1995;50(4):595-601.
- 47. Khorram O, Laughlin G, Yen SSC. Endocrine and metabolic effects of long-term administration of (Nle) growth hormonereleasing hormone(1-29) NH2 in age-advanced men and women.J Clin Endocriol Metabol 1997;82:1472-1479.
- Rafael H. Cerebral atherosclerosis and oxidative stress in some challenging diseases. J Neurol Sci(Turk) 2003;20(3):185-188. www.jns.dergisi.org. Accessed on: 02.02.2009.
- Merriam GR, Schwartz RS, Vitiello MV. Growth hormonereleasing hormone and growth hormone secretagogues in normal aging.Endocrine 2003;22:41-48.
- Sun Y, Wang P, Zheng H, Smith RG. Ghrelin stimulation of growth hormone release and appetite is mediated through the

growth hormone secretagogue receptor. Proc Nat Acad Sci (USA) 2004;101:4679-4684.

- Chapman IM, Bach MA, Van Cauter E, et al. Stimulation of the growth hormone (GH)-insulin-like growth factor I axis daily oral administration of a GH-secretagogue (MK-677) in healthy elderly subjects. J Clin Endocrinol Metab 1996;81: 4249-4257.
- 52. Nass R, Pezzoli SS, Oliveri MC, et al. Effects of a oral ghrelin mimetic on body composition and clinical outcome in healthy older adults: A randomized trial. Ann Intern Med 2008;149:601-611.
- Yujin S, Tamotsu Sh, Asuka O, et al.Hypothalamic growth hormone secretagogue receptor regulates growth hormone secretion,feeding,and adiposity.J Clin Invest 2002;109;1429-1436.
- Rafael H, Mego R, Moromizato P, García W, Rodriguez J. Omental transplantation for type2 diabetes mellitus: A report of two cases. Case Rep Clin Pract Rev 2004;5:481-486.
- Rafael H, Mego R, Alcalá A. Visual improvement following omental transplantation on the ischemic optic chiasma.J Neurol Sci (Turk) 2003;20(3):185-188.
- Rafael H. Onset of the symptoms in Alzheimer's disease. MED Sci Monit 2008:14(10):LE15-16. www.medscimonit.com. Accessed on: 01.03.2009.
- Rafael H. Isquemia hipotalámica y diabetes mellitus tipo 2. Rev Mex Cardiol 2007;18(4):185-187. www.medigraphic. com. Accessed on: 06.04.2009. Accessed on: 01.03.2009.



- 58. García-Gómez I, Goldmith HS, Angulo J, Prados A, López-Hervás P, Cuevas B, et al. Angiogenic capacity of human omental stem cells. Neuropl Res 2005;27(8):807-811.
- 59. Rafael H. Aplicación clínica del epiplón en el sistema nervioso central. Acta Méd Per 2008;25(3):176-180.
- 60. Li ZG,Yu ZC,Wang DZ, et al. Influence of acetylsalicylate on plasma lysophosphatidic acid level in patients with ischemic cerebral byascular disease.Neurol Res 2008;30(4):366-369.
- 61. Ogawa H, Nakayama M, Morimoto T, et al. Low –dose aspirin for primary prevention of atherosclerotic events in patients with type 2 diabetes. JAMA 2008;300:2134-2141.
- Rafael H, Rodriguez J. Drogas antiinflamatorias no-esteroideas para la hipertensión esencial. Rev Fac Med UNAM 2009;52(5):227-229.
- 63. Reid J, Macdougall AI, Andrews MM. Aspirin and diabetes mellitus. Br Med J 1957;2:1071.
- 64. Hayashino Y, Henneken CH, Kurth T. Aspirin use and risk of type 2 diabetes in apparently healthy men. Am J Med 2009;122(4):374-379.
- Rafael H, Mego R, Moromizato P, García W. Omental transplantation for temporal lobe epilepsy:Report of two cases. Neurol India 2002;50:71-74.
- 66. Wahner AD, Bronstein JM, Bordelon YM, Ritz B. Nonsteroidal anti-inflammatory drugs may protect against Parkinson's disease.Neurology 2007;69:1836-1842.